Title: PHOSPHOSPECIFIC PAK ANTIBODIES AND DIAGNOSTIC

KITS

Inventor(s): Tod R. SMEAL et al. DOCKET NO.: 034536-0220

A. Patient with villous adenoma with high grade adenocarcinoma in situ

Colon carcinoma in situ/high grade dysplasia



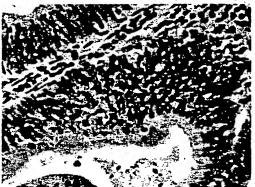

Benign epithelium distant from Adenoma



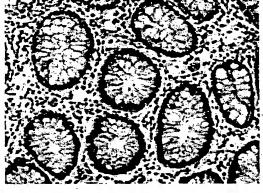

Hematoxylin and Eosin stain

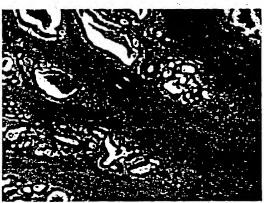

IIIIe: PHOSPHOSPECIFIC PAK ANTIBODIES AND DIAGNOSTIC KITS Inventor(s): Tod R. SMEAL et al. DOCKET NO.: 034536-0220

B. Patient with stage III metastatic adenocarcinoma



Colon Adenocarcinoma



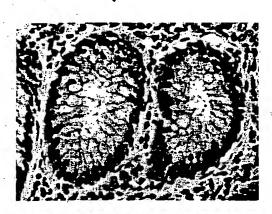

Benign Epithelium



Hematoxylin and Eosin stain

C. Section of normal colon from patient (patient details unknown)